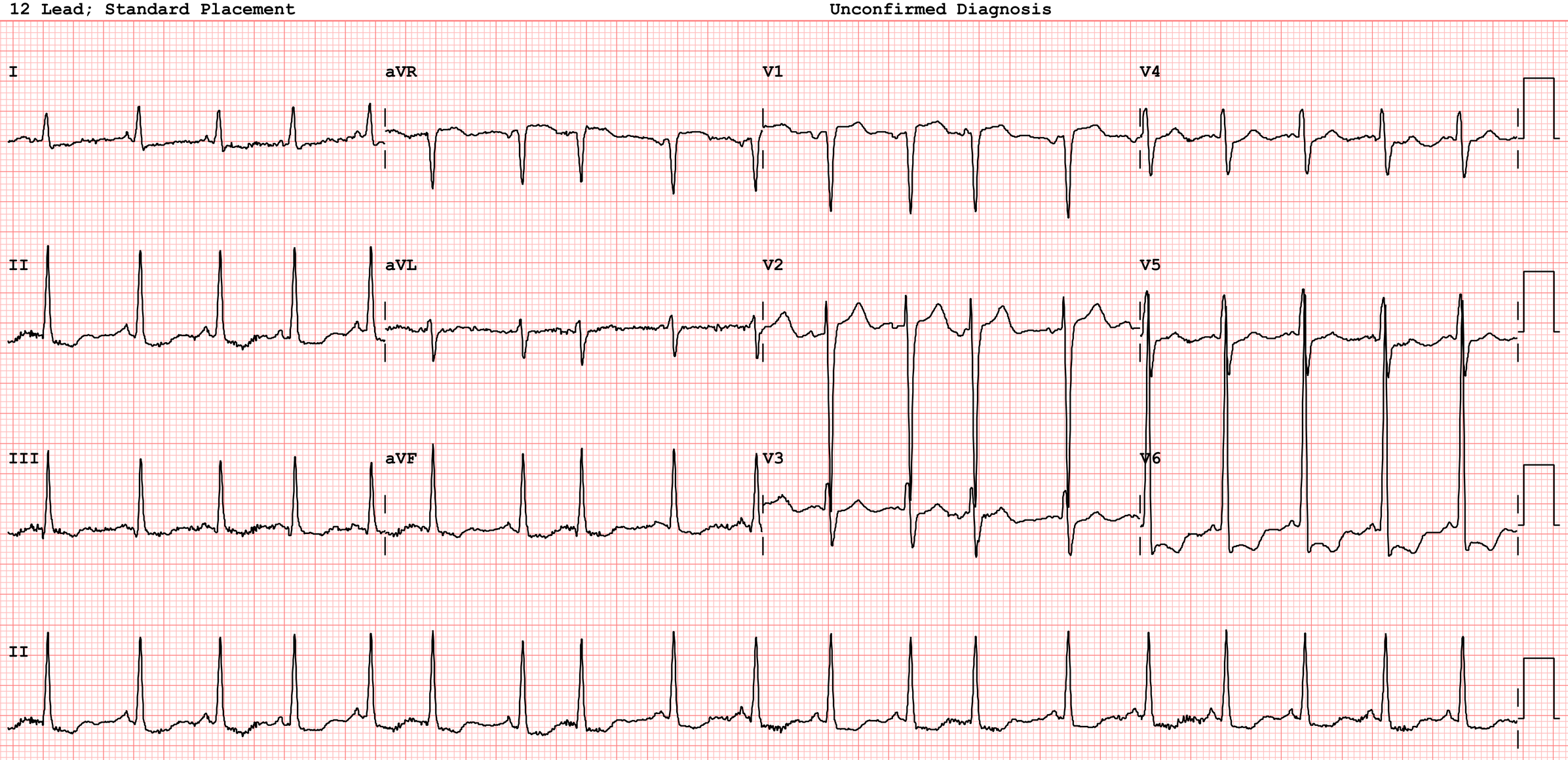
VUTNURI RAJAIAH 05/02/2024 12:39:45

67 Years Male SRINIVASA HEART CENTRE,HNK,WGL.

Rate	115	. SINUS TACHYCARDIA.....rate> 99
RR	522	. MULTIFORM VENTRICULAR PREMATURE COMPLEXES.....short R-R, variable morphology
PR	100	. PROBABLE LEFT ATRIAL ENLARGEMENT.....P >50mS, <-0.10mV V1
QRSD	100	. ABNORMAL R-WAVE PROGRESSION, LATE TRANSITION.....QRS area<0 in V5/V6
QT	306	. LVH WITH SECONDARY REPOLARIZATION ABNORMALITY.....multi-LVH criteria, abnrm ST-T
QTcB	424	. MINIMAL ST ELEVATION, ANTEROLATERAL LEADS.....ST >0.08mV, I aVL V2-V6
QTcF	380	. ARTIFACT IN LEAD(S) I,II,III,aVL,aVF,V5 AND BASELINE WANDER IN LEAD(S) V5,V6
--AXIS--		
P	65	
QRS	70	
T	247	

- ABNORMAL ECG -

12 Lead; Standard Placement Unconfirmed Diagnosis



Device: Speed: 25 mm/sec Limb: 10 mm/mV Chest: 10.0 mm/mV F 60~ 0.15-150 Hz 100B CL P?